



Application of the Lalonde (horizontal-only scar) breast reduction technique for correction of gynaecomastia in dark skinned patients

Fawz Kazzazi¹, Charles M. Malata^{2,3,4}

¹School of Clinical Medicine, University of Cambridge, Cambridge, UK; ²Department of Plastic & Reconstructive Surgery, Addenbrooke's Hospital, Cambridge University Hospitals NHS Foundation Trust, Cambridge, UK; ³Cambridge Breast Unit, Cambridge, UK; ⁴Anglia Ruskin University School of Medicine, Chelmsford & Cambridge, UK

Correspondence to: Professor Charles M. Malata. Department of Plastic & Reconstructive Surgery, Addenbrooke's Hospital, Cambridge University Hospitals NHS Foundation Trust, Cambridge, UK. Email: cmalata@hotmail.com.

Abstract: Surgical correction of gynaecomastia sometimes necessitates skin reduction in addition to resection of glandular tissue and liposuction of the fat deposits. Many skin reduction techniques have been described but all suffer from very noticeable and often poor scars that can manifest as hypertrophic or keloid scars in patients with dark skin. Three large gynaecomastia patients undergoing a modification of the Lalonde “no vertical scar” breast reduction technique designed to reduce the extent of scarring were reviewed. The Lalonde “no vertical scar” technique was successfully applied to three patients of African extraction with acceptable postoperative scarring. A description of the technique and the cosmetic results are presented. The Lalonde technique of female breast reduction can be applied to the treatment of male breast enlargement in patients at high risk of scar complications. It provides an alternative to the more widely used concentric skin reduction techniques. To our knowledge, this is the first report in literature of the application of the Lalonde “no vertical scar” surgical technique to the treatment of gynaecomastia in patients with darkly pigmented skin.

Keywords: Gynaecomastia; open excision; liposuction; skin reduction; breast scars; horizontal-only scars; post massive weight loss; African patient; keloid; hypertrophic scars; breast reduction; non-Caucasian

Submitted Sep 14, 2018. Accepted for publication Oct 15, 2018.

doi: [10.21037/gs.2018.10.03](https://doi.org/10.21037/gs.2018.10.03)

View this article at: <http://dx.doi.org/10.21037/gs.2018.10.03>

Introduction

Gynecomastia denotes benign enlargement of the male breast due to a proliferation of ductal, stromal, and/or fatty tissue due to imbalance of androgen and oestrogen (1). It is a common problem which can be seen in up to 65% of men (2), and can result in noticeable enlargement of the chest with negative implications on the patient's quality of life (3). In a third of patients it presents initially in adulthood (4), particularly following therapeutic androgen-inhibiting treatment. If the gynaecomastia is long-standing, fibrosis and hyalinization of the glandular tissue occurs—making it no longer amenable to medical intervention leaving surgery the only remaining option (4).

Although gynaecomastia surgery has evolved toward less invasive approaches (2), in patients with larger amounts of tissue, significant skin excess and/or ptosis a traditionally invasive approach is still required. Standard subcutaneous mastectomy is effective in removing the breast tissue but often leaves redundant skin (visible skin folds) (5). Poor cosmetic outcome due to the scars is a very common complication (1). In female breast reduction, scarring is the main reason for dissatisfaction, and procedures with the lowest scar burden are preferred (5-7). Redundant skin can also occur following glandular excision, requiring skin resection for complete treatment (8). The greatest risk is in patients with large gynaecomastia (Simon's grade IIb or III),

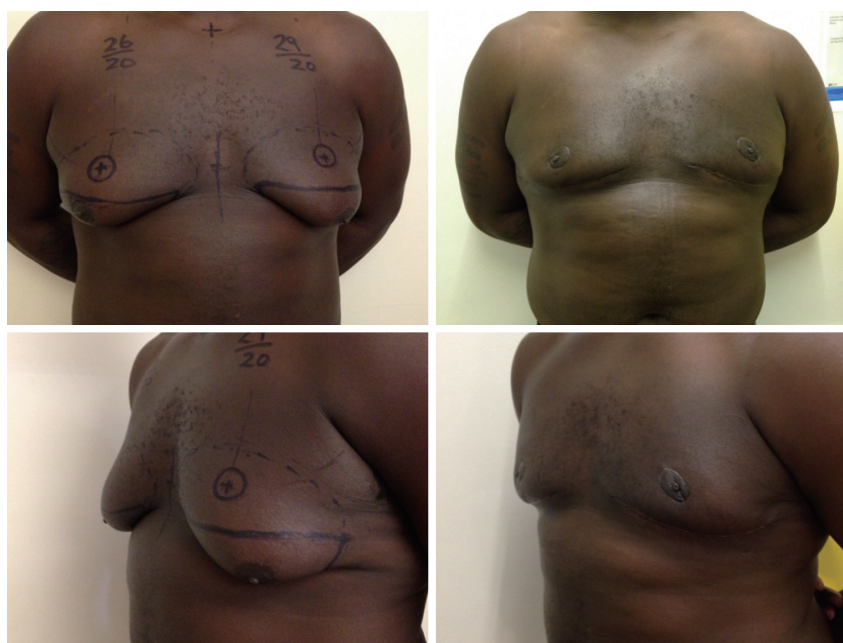

Figure 1 Patient A: a 59-year-old man with moderately large asymmetrical gynaecomastia (left larger than right) with good skin quality, moderate skin excess and well-developed inframammary folds. He underwent correction of bilateral gynaecomastia entailing liposuction, open glandular excision and nipple transposition using the Lalande technique, shown preoperatively (left) and postoperatively (right).

poor skin quality and after massive weight loss. Reported techniques employed for skin reduction include the concentric Benelli-type resection, the Lejour vertical scar, lateral wedge, elliptical, and inverted-T excisions. Patients with very large or ptotic breasts are also suitable candidates for elliptical mastectomy and free nipple grafting.

The most commonly used breast reduction method utilises the Wise pattern, due to its favourable breast projection in female breast reduction (9). It leaves both a horizontal and vertical scar (10). However, the lack of breast projection in the flatter male chest makes the vertical component of the T-scar more visible, and so removal of this reduces the potential scar burden on the patient. This makes the Lalande no-vertical-scar technique particularly attractive. It was therefore surmised that application of this technique to male breasts might result in reduced scarring while enabling effective reduction of the glandular tissue.

Case presentation

Surgical technique

The surgeon adopted a modification of the original Lalande technique used for female patients (11). The patient profile

is marked up in the upright sitting position beginning with the midline and breast meridians. The ideal new nipple position is determined; this is roughly the level of the inferolateral border of the pectoral muscle in the breast meridian (12). A 2 cm circle is outlined centered on this ideal nipple position. The outlines of the breast tissue are marked, then a horizontal line is drawn on the breast mound 7 cm (minimum 5 cm) from the central point of the neo-areolar position (*Figure 1*). This line is then connected to the inframammary fold and the resulting ellipse outlines the area to be de-epithelialized. All procedures were performed under general anaesthetic with an overnight hospital stay.

Intra-operatively, the breast tissue is infiltrated with standard liposuction solution. The breast is then liposuctioned to reduce the volume and an inferior ellipse of the breast is de-epithelialized apart from a 2 cm disc of areola around the nipple (*Figure 2*). The neo-areolar disc is excised full-thickness to the level of the glandular tissue. The superior incision is deepened to the level of the residual glandular tissue, which is then resected sharply leaving an adequate dermal-fat flap sufficient to vascularize the nipple. After establishing the meticulous haemostasis, the de-epithelialized inferior flap is advanced superiorly to align the nipple-areolar with the neo-areola “button-



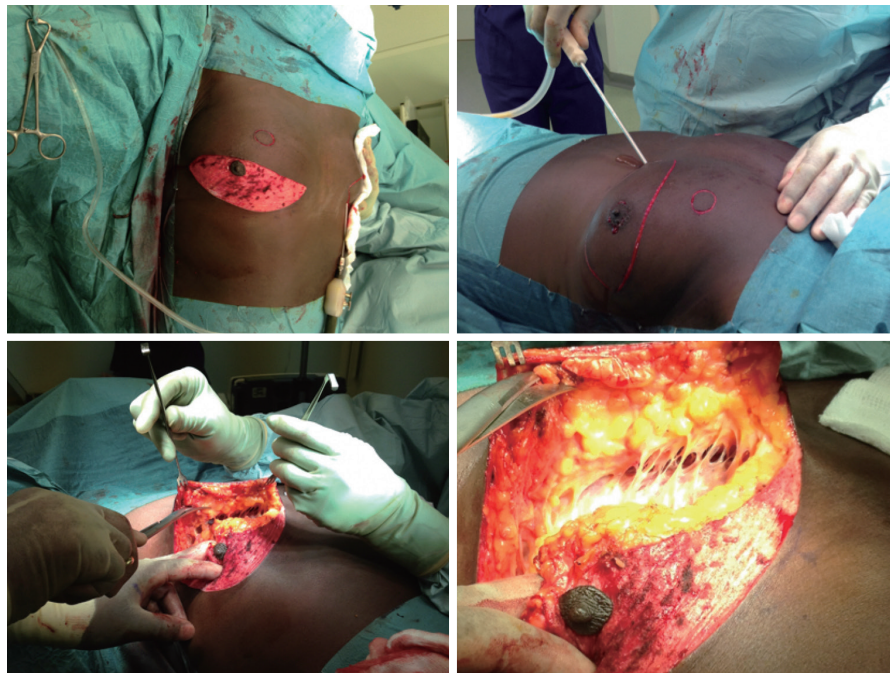

Figure 2 Intra-operative images of Lalonde technique.

hole". The flap is then secured to the chest wall with 2/0 polydioxanone (PDS) sutures, while the superior flap is pulled inferiorly and secured to the inframammary fold with the same suture material. Standard closure is performed (*Figure 3*). Around the nipple, 3/0 vicryl deep dermal and 4/0 Monocryl subcuticular stitches are used, and for the horizontal incision 3/0 Monocryl in two-layers. A suction drain is inserted underneath the inferior flap. During the subcuticular closure, an attempt is made to cinch the horizontal incision in order to shorten its length. Patients are kept in hospital overnight. The resected tissue is sent for histology.

Cases and follow-up

The Lalonde technique was applied in the surgical treatment of large gynaecomastia in three dark-skinned patients (A, B, C).

Patient A

A 59-year-old man of Afro-Caribbean descent and Fitzpatrick type 6 skin colour was referred by his oncologist with 1–2-year history of bilateral painful breast enlargement following anti-androgen therapy for his prostate cancer.

Examination revealed moderately large asymmetrical gynaecomastia (left larger than right) with good skin quality, moderate skin excess and well-developed inframammary folds (*Figure 4*). The consistency of the breast tissue was soft and the distribution diffuse but the left breast was tender to palpation.

The patient underwent a 3-hour gynaecomastia correction which entailed liposuction, open glandular excision and nipple transposition using the Lalonde technique (*Figures 2,3*). Liposuction yielded 200 mL fat from each breast whilst the tissue resection was 89 g from the right and 94 g from the left.

There were no early postoperative problems apart from mild bruising, diffuse tenderness and severe pain in the anterior axillary fold areas at the sites of the liposuction which needed symptomatic treatment with cold compresses and codeine. At 6 weeks, he was advised to start using Kelo-cote™ silicone gel cream twice daily. Five months post-operatively he was completely pain-free but was noted to have mild scar hypertrophy on the left horizontal scar. He subsequently required triamcinolone injections into the symptomatic horizontal scars bilaterally four times over a 2-year period. This was very effective with symptomatic relief and softening and flattening of the scars (*Figure 4*).



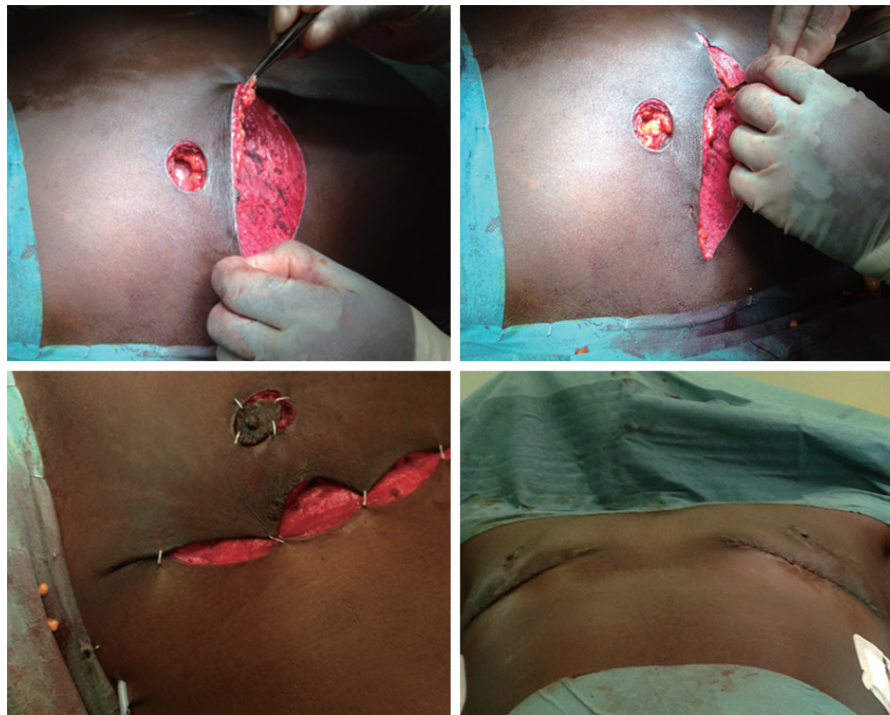

Figure 3 Intra-operative images of nipple transposition and inframammary incision used in Lalonde technique.

Now, over 3 years later he has acceptable cosmetic results with which he is very pleased.

Patient B

A 39-year-old Afro-Caribbean (Fitzpatrick type 6) had had gynaecomastia since puberty, with a positive immediate family history. He sought assistance because it limited his choice of clothes, made him very self-conscious, and sensitive to comments from peers. Examination revealed a well-built young man with very large gynaecomastia associated with skin excess, ptosis, well-developed inframammary folds and only fair skin quality (*Figure 1*). The glandular tissue had a firm consistency.

The patient underwent a 2.5-hour procedure comprising liposuction, open glandular excision and skin reduction with nipple transposition by Lalonde-type breast reduction technique (*Figures 2,3*). There was 200 mL liposuction from each breast, 88 g tissue resection on the right and 100 g on the left. Although the procedure was uneventful, 4 days post-operatively he developed a left breast haematoma which was evacuated under general anaesthetic.

He went on to heal with no further problems and achieved satisfactory correction of the ptosis, breast

size and chest wall contour (*Figure 1*) with which he is very pleased. He, however, developed symptomatic scar hypertrophy which required several treatments with silicone gel cream and triamcinolone injection on the side that was complicated by the haematoma. The postoperative photos were taken 12 months later, but follow-up in consultation 2 years later the patient reports that he was very pleased with the results.

Patient C

A 26-year-old man of North-African origin (Fitzpatrick type 5 skin) presented with large pendulous breasts with excess skin comprised mainly of glandular tissue, pseudo-ptosis (grade III), granular-spongy consistency and poor skin quality. The breasts were noticeably asymmetrical with the left larger than the right (*Figure 5*). He had voluntarily lost 37 kg (from 135 kg) over 8 years with no significant medical history.

The procedure took 2 hours and required 420 mL of liposuction on the right breast and 530 mL on the left. There were no intra or early postoperative complications and the patient has been very pleased with the cosmetic results (*Figure 5*). The patient was last photographed at



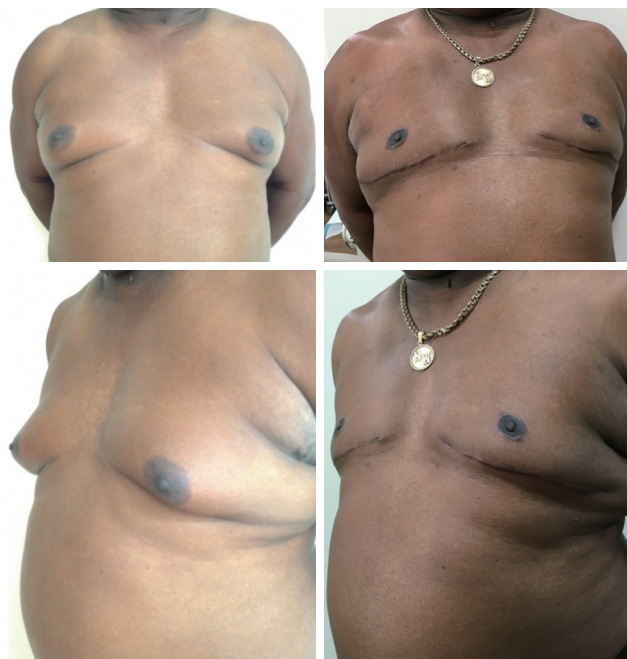

Figure 4 Patient B: a 39-year-old man a well-built young man with very large gynaecomastia associated with skin excess, ptosis, well-developed inframammary folds and only fair skin quality. He underwent correction of bilateral gynaecomastia entailing liposuction, open glandular excision and nipple transposition using the Lalonde technique, shown preoperatively (left) and postoperatively (right).

14-months post-operatively (*Figure 6*); he currently has no complaints.

Discussion

To our knowledge, this is the first report in literature on the application of the Lalonde “no vertical scar” breast reduction technique to darkly pigmented male patients for the treatment of gynaecomastia. The Lalonde horizontal scar breast reduction technique utilizes the same incisions as the Wise pattern (T-scar) but eliminates the vertical scar—leaving the periareolar and inframammary components only (11). This reduces the scar burden. The goal of minimizing scar tissue is of particular importance in patients with darkly pigmented skin. Significant scar hypertrophy and keloid formation are more common in this population (13), and this reduces their satisfaction with the procedure. This case series demonstrates the successful use of the Lalonde technique in three patients of African



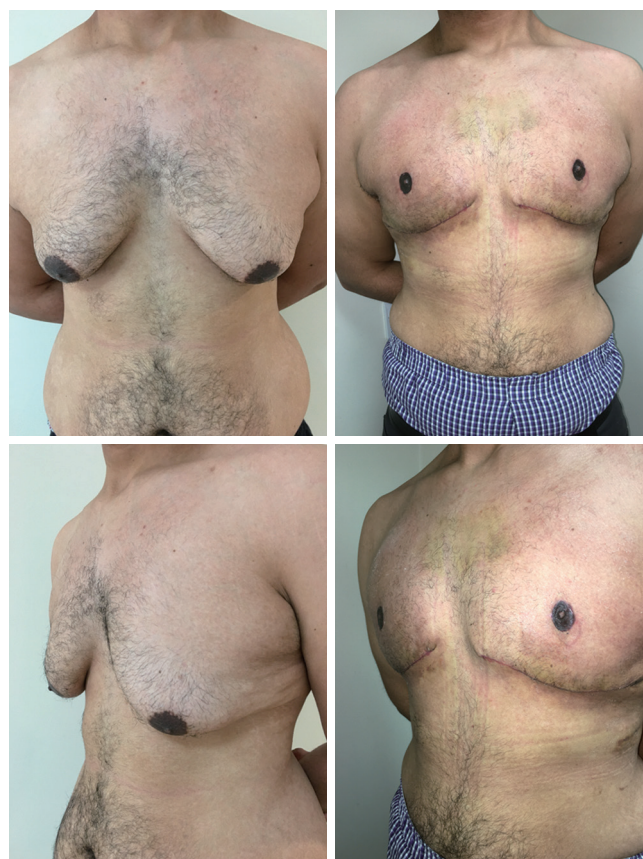

Figure 5 Patient C: a 26-year-old presented with large pendulous breasts with excess skin comprised mainly of glandular tissue, pseudo-ptosis (grade III), granular-spongy consistency and poor skin quality. The breasts were noticeably asymmetrical with the left larger than the right. He underwent correction of bilateral gynaecomastia entailing liposuction and nipple transposition using the Lalonde technique, shown preoperatively (left) and postoperatively (right).

descent yielding cosmetic results found satisfactory by both surgeon and patients.

Two patients developed hypertrophic scarring (treated conservatively) but this may have been exacerbated in the traditional Wise pattern (T-scar) technique for gynaecomastia correction due to the extra scar and the tension on the peri-areolar incisions from concentric skin reduction (13-15). This is avoided in the buttonholing areolar siting technique during the Lalonde procedure. The hypertrophic scars developed on the side of a haematoma in one patient and the medial sides of the horizontal scar in another. The latter can be minimised or avoided altogether



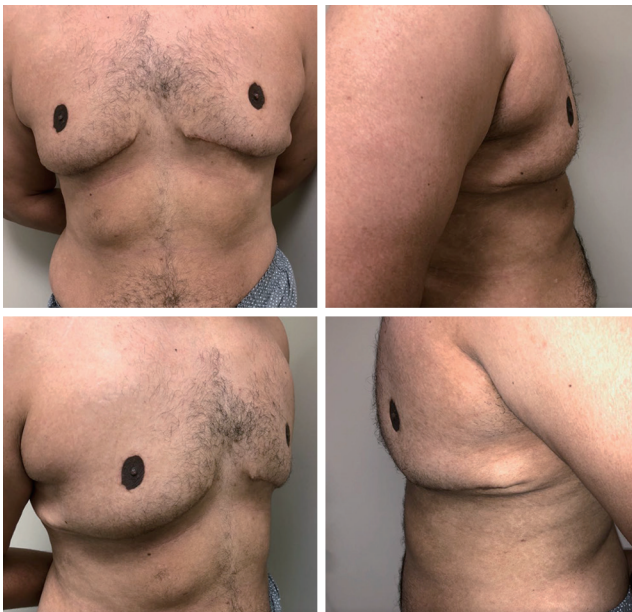

Figure 6 Patient C photographed at 14 months post-operatively. The four views demonstrate good scar healing and excellent cosmetic results.

by keeping the horizontal incision medially towards the sternum.

Our three gynaecomastia patients presented with different aetiologies: secondary to hormonal therapy, post-pubertal primary, and post-weight loss primary. In all three the principal concern was the aesthetic appearance of the chest which affected each patient's confidence. Following the procedure, all three patients were very pleased with the cosmetic outcomes and it has positively impacted their lives e.g., improved confidence with or without clothing. Patients with darkly pigmented skin have a well-known propensity for keloid scar formation (16). Scars affect patients' overall wellbeing. Moreover, this has an impact on their perception of personal appearance, and this influences satisfaction with surgery especially when the scars are in sensitive places on the body or cannot be covered by clothes (17,18). Improving cosmetic outcomes of scars can be done before the post-operative phase by selecting the surgical method that utilizes fewer incisions in more sensitive locations.

Employing the Lalonde technique leaves patients with a peri-areolar scar, well-perfused nipples without requirements for a free nipple graft, and infra-mammary fold scars. The scars can become hypertrophic especially if there are problems with healing or at their medial (sternal)

ends. It is the patient-reported scar severity and scar visibility, rather than the clinicians' view, that are correlated with psychosocial distress (19). Therefore, it is key that these three patients were pleased with the surgical outcome and eventual/ final scar burden of the procedure.

Conclusions

The Lalonde no-vertical scar mammoplasty technique was successfully used to reduce the breasts of three dark-skinned male patients with gynaecomastia. Satisfactory outcomes with which the patients are very pleased were achieved. In patients with gynecomastia, it is important to reduce the overall scar burden in order to improve patient satisfaction with the procedure. The benefits of scar minimization are perhaps of increased significance in patients who have darker pigmented skin due to their greater overall risk of keloid/ hypertrophic scar formation.

Acknowledgments

None.

Footnote

Conflicts of Interest: The authors have no conflicts of interest to declare.

Informed Consent: Written informed consents were obtained from the patients for publication of the case report and any accompanying images.

References

1. Niewoehner CB, Schorer AE. Gynaecomastia and breast cancer in men. *BMJ* 2008;336:709-13.
2. Brown RH, Chang DK, Siy R, et al. Trends in the Surgical Correction of Gynecomastia. *Semin Plast Surg* 2015;29:122-30.
3. Fagerlund A, Cormio L, Palangi L, et al. Gynecomastia in Patients with Prostate Cancer: A Systematic Review. *PLoS One* 2015;10:e0136094.
4. Lee JH, Kim IK, Kim TG, et al. Surgical correction of gynecomastia with minimal scarring. *Aesthetic Plast Surg* 2012;36:1302-6.
5. White CP, Farhang Khoei H, Kattan AE, et al. Breast reduction scars: a prospective survey of patient preferences. *Aesthet Surg J* 2013;33:817-21.

6. White CP, Farhang Khoei H, Hynes NM. Response to "Limitations of the horizontal (no vertical scar) breast reduction". *Aesthet Surg J* 2014;34:197.
7. Sprole AM, Adepoju I, Ascherman J, et al. Horizontal or vertical? an evaluation of patient preferences for reduction mammoplasty scars. *Aesthet Surg J* 2007;27:257-62.
8. Hammond DC. Surgical correction of gynecomastia. *Plast Reconstr Surg* 2009;124:61e-8e.
9. Swanson E. Limitations of the Horizontal (No Vertical Scar) Breast Reduction. *Aesthet Surg J* 2014;34:195-6.
10. White CP, Hynes NM. The horizontal breast reduction: Surgical tips for maintaining projection. *Can J Plast Surg* 2013;21:167-72.
11. Lalonde DH, Lalonde J, French R. The no vertical scar breast reduction: a minor variation that allows to remove vertical scar portion of the inferior pedicle wise pattern T scar. *Aesthetic Plast Surg* 2003;27:335-44.
12. Tanini S, Lo Russo G. Shape, Position and Dimension of the Nipple Areola Complex in the Ideal Male Chest: A Quick and Simple Operating Room Technique. *Aesthetic Plast Surg* 2018;42:951-7.
13. Ud-Din S, Bayat A. New insights on keloids, hypertrophic scars, and striae. *Dermatol Clin* 2014;32:193-209.
14. Cruz-Korchin N, Korchin L. Vertical versus Wise pattern breast reduction: patient satisfaction, revision rates, and complications. *Plast Reconstr Surg* 2003;112:1573-8; discussion 1579-81.
15. Magdy A. A Limited Scar Approach to Massive Gynecomastia. *Egypt J Plast Reconstr Surg* 2008;32:229-35.
16. Ud-Din S, Bayat A. New insights on keloids, hypertrophic scars, and striae. *Dermatol Clin* 2014;32:193-209.
17. Stewart SA, Dougall GM, Tafuro EM. The Use of Silgel STC-SE, a Topical Silicone Gel for the Treatment and Reduction of Hypertrophic and Keloid Scars. *Plast Reconstr Surg Glob Open* 2016;4:e1183.
18. de Giorgi V, Sestini S, Mannone F, et al. The use of silicone gel in the treatment of fresh surgical scars: a randomized study. *Clin Exp Dermatol* 2009;34:688-93.
19. Brown BC, Moss TP, McGrouther DA, Bayat A. Skin scar preconceptions must be challenged: importance of self-perception in skin scarring. *J Plast Reconstr Aesthet Surg* 2010;63:1022-9.

Cite this article as: Kazzazi F, Malata CM. Application of the Lalonde (horizontal-only scar) breast reduction technique for correction of gynaecomastia in dark skinned patients. *Gland Surg* 2019;8(3):287-293. doi: 10.21037/gs.2018.10.03